# Detection of ectopic parathyroid adenoma by early Tc-99m sestamibi imaging

Vani VIJAYAKUMAR and Matthew E. ANDERSON

Nuclear Medicine Section, Department of Radiology, UTMB, Galveston, TX, USA

Localization of Tc-99m sestamibi (MIBI) by parathyroid adenomas (PA) is well known. Typically the radionuclide washes out slowly from the PAs located in the neck. Rapid washout from some PAs has been reported. Various hypotheses have been postulated for slow and rapid clearance of MIBI from PAs, located in the neck. However, the washout of MIBI from ectopic parathyroid adenoma (EPA) in not well reported. We present a case of EPA with rapid washout of MIBI. Hence, early MIBI imaging plays an important role in the evaluation of EPA.

Key words: ectopic, parathyroid adenoma, sestamibi, clearance

### INTRODUCTION

EPA causing primary hyperparathyroidism (PHP) is well known. Eighty-five percent of the cases of PHP are due to the adenoma. However, in about 10% of cases, parathyroid adenomas can present in ectopic locations. 1 Mediastinum is one of the most common locations for EPA. EPAs are usually small and difficult to localize and often times require SPECT imaging.<sup>2-4</sup> Various imaging modalities are performed to localize parathyroid adenomas responsible for primary or persistent hyperparathyroidism. Ultrasound, CT, MRI, and MIBI scintigraphy are the commonly used imaging modalities for this purpose. 5–18 Recently PET and SPECT with CT fusion imaging are showing more promise in difficult cases.<sup>3,19</sup> MIBI is an extensively used radionuclide in scintigraphy imaging. Other radionuclides used in scintigraphy include thallium-201 and Tc-99m tetrofosmin. 14,20

EPAs are detected either in the preoperative work up of patients who present with hypercalcemia or in post parathyroidectomy patients with persistent hypercalcemia.

The purpose of this case report is to show the rapid clearance of MIBI from the EPA and to demonstrate the usefulness of early imaging in the diagnosis of EPA.

E-mail: vavijaya@utmb.edu

### CASE REPORT

The patient is a 57-year-old white female with history of bilateral nephrolithiasis who presented with elevated serum calcium and intact parathyroid hormone (PTH). PHP was clinically suspected and a Tc-99m MIBI study was requested. The early and delayed planar MIBI study performed demonstrated no persistent focal activity in the neck and thyroid bed but a focal area of increased radiotracer uptake in the left upper chest on early images (Fig. 1). An EPA was suspected and a follow-up MRI was recommended. However, the patient underwent a standard neck exploration with dissection up to the aortic arch and left inferior parathyroidectomy. The surgery was terminated after extensive deep areolar tissue search and the initial frozen section pathology of one of the specimens identified parathyroid tissue. However, the final histopathology of the removed left parathyroid gland demonstrated no hyperfunctioning adenoma, and the patient continued to have hypercalcemia postoperatively. A repeat MIBI scan was performed which re-demonstrated a focal area of increased radiotracer uptake in the left chest in the early images. A follow-up MRI demonstrated a left lung mass and a CT was recommended. The CT demonstrated a  $2.3 \times 1.2$  cm mass in the anterior mediastinum suspicious for parathyroid adenoma.

The patient underwent another exploratory surgery of the chest with median sternotomy which localized the mass in the anterior mediastinum that was excised and had a weight of 3.1 grams. The histopathology was consistent with the parathyroid adenoma. The patient's calcium levels normalized after the second operation.

Vol. 19, No. 2, 2005 Case Report 157

Received August 11, 2004, revision accepted October 12, 2004.

For reprint contact: Vani Vijayakumar, M.D., Clinical Sciences Bldg., Rm 2.474, 301 University Blvd., Galveston, TX 77555-0793, USA.

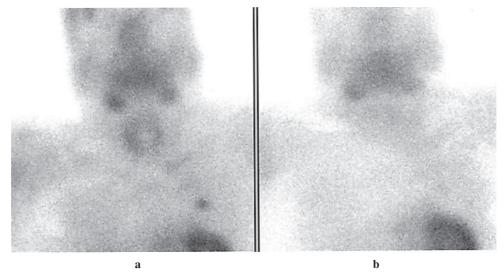

**Fig. 1** Tc-99m sestamibi early (a) static image of anterior neck and chest demonstrating a focal area of increased uptake in left chest and delayed image (b) demonstrating washout from EPA.

# **DISCUSSION**

EPA is a common cause of unsuccessful surgery with persistent hypercalcemia. <sup>15</sup> Accurate localization of the EPA is warranted for a successful re-operation. Failure rate after standard initial neck exploration surgery is 5 to 10%. <sup>16</sup> Several causes have been identified for the failure rate including a multi nodular goiter, poor surgical technique, pathological misdiagnosis and ectopic glands. New localization and surgical techniques have been developed including preoperative injection of a radionuclide and intraoperative localization with a gamma probe, intraoperative measurement of PTH, video and robot assisted mediastinal surgery and pin hole SPECT. <sup>16,17,21–24</sup>

MIBI scintigraphy has been widely used in the preoperative localization of parathyroid adenomas including the ectopic glands. SPECT imaging is often required to localize ectopic glands. Immediate and two hour delayed images of the neck and chest are routinely performed in the evaluation of PHP. MIBI localizes both in the thyroid and parathyroid glands initially. On delayed images MIBI washes out from thyroid and normal parathyroid glands with persistent radioactivity in hyperfunctioning parathyroid adenoma located in neck. Rapid washout has been reported from some parathyroid adenomas located in the neck. <sup>25,26</sup> However, the washout mechanism from EPA is not well described.

The MIBI radiotracer uptake and clearance by parathyroid adenomas are not well known. <sup>18,25–29</sup> Increased gland metabolism with cells rich in mitochondria and cell proliferation index have been suggested. <sup>18,26</sup> The sensitivity and specificity depend on the size and cellularity of the glands and PTH level. <sup>28,29</sup> Adenomas weighing more than one gram have greater than 95% sensitivity. Adenomas as small as 0.3 gram are detectable by the localization

studies.

Hyperfunctioning parathyroid adenomas located in neck and EPA typically demonstrate delayed washout.<sup>2–17,30,31</sup> However, rapid washout of MIBI from PA located in neck has also been reported.<sup>25–27,32</sup> Hence early imaging played an important role in those cases. The uptake and clearance mechanism of MIBI from EPA is usually similar to PA. However, the concept of early washout from EPA has not been raised in the previous reports. Hence, we demonstrate from this case report the importance of early MIBI imaging in the diagnosis of EPA.

# REFERENCES

- Bienvenu M, Amar L, Vignaux O, Fulla Y, Bonnichon P, Richard B, et al. Diagnosis of ectopic mediastinal parathyroid adenomas: value of cardiac MRI. *J Radiol* 2003; 84: 1969–1973.
- 2. Itoh K, Ishizuka R. Tc-99m-MIBI scintigraphy for recurrent hyperparathyroidism after total parathyroidectomy with autograft. *Ann Nucl Med* 2003; 17: 315–320.
- Ng P, Lenzo NP, McCarthy MC, Thompson I, Leeman PJ. Ectopic parathyroid adenoma localized with sestamibi SPECT and image-fused computed tomography. *Med J Aust* 2003; 179: 485–487.
- Rubello D, Casara D, Fiore D, Muzzio P, Zonzin G, Shapiro B. An ectopic mediastinal parathyroid adenoma accurately located by a single-day imaging protocol of Tc-99m pertechnetate-MIBI subtraction scintigraphy and MIBI-SPECT-computed tomographic image fusion. *Clin Nucl Med* 2002; 27: 186–190.
- Saky MT, Hasinski S, Rose LI. Ectopic primary hyperparathyroidism. *Endocr Pract* 2001; 7: 272–274.
- Unnikishnan AG, Seshadri MS, Rajaratnam S, Krishnaveni, Nair A, Shanthly N. <sup>99m</sup>Tc-Sestamibi scan in a patient with an ectopic parathyroid adenoma. *J Assoc Physicians India* 2000; 48: 1113–1115.

- 7. Sofferman RA, Nathan MH. The ectopic parathyroid adenoma: a cost justification for routine preoperative localization with technetium Tc 99m sestamibi scan. *Arch Otolaryngol Head Neck Surg* 1998; 124: 649–654.
- 8. Berna L, Caixas A, Piera J, Gomez G, Matias-Guiu X, Estorch M, et al. Technetium-99m methoxyisobutylisonitrile in localization of ectopic parathyroid adenoma. *J Nucl Med* 1996; 37: 631–633.
- Ozalp E, Bluemke D, Civelek AC. (99m)Tc sestamibi accumulation in the chest mimicking an ectopic parathyroid adenoma. Semin Nucl Med 2002; 32: 223–227.
- Batsakis C, Kalkana C, Ilias I, Panoutsopoulos G, Christakopoulou I. Giant Mediastinal Parathyroid Adenoma in a Woman with Hypercalcemia. *Clin Nucl Med* 2001; 26: 950–951.
- Sahin M, Er C, Unlu Y, Tekin S, Seker M. An ectopic parathyroid gland in the left axillary region; case report. *Int* Surg 2004; 89: 6–9.
- Adams BK, Devi RT, Al-Haider ZY. Tc-99m sestamibi localization of an ectopic mediastinal parathyroid tumor in a patient with primary hyperparathyroidism. *Clin Nucl Med* 2004; 29: 388–389.
- Bozkurt MF, Ugur O, Hamaloglu E, Sayek I, Gulec SA. Optimization of the gamma probe-guided parathyroidectomy. *Am Surg* 2003; 69: 720–725.
- Hiromatsu Y, Ishibashi M, Nishida H, Okuda S, Miyake I. Technetium-99m tetrofosmin parathyroid imaging in patients with primary hyperparathyroidism. *Intern Med* 2003; 39: 101–106.
- Morbois-Trabut L, Saad N, Gervaise N, Legmann P, Lecomte P. Diagnostic strategy in persistent hyperparathyroidism. Report of two cases and review of the literature. *Ann Endocrinol* 2002; 63: 18–22.
- Boggs JE, Irvin GL 3rd, Carneiro DM, Molinari AS. The evolution of parathyroidectomy failures. *Surgery* 1999; 126: 998–1002.
- 17. Quiros RM, Warren W, Prinz RA. Excision of a mediastinal parathyroid gland with use of video-assisted thoracoscopy, intraoperative <sup>99m</sup>Tc-sestamibi scanning and intraoperative monitoring of intact parathyroid hormone. *Endocr Pract* 2004; 10: 45–48.
- Pinero A, Rodriguez JM, Martinez-Barba E, Canteras M, Stiges-Serra A, Parrilla P. Tc99m-sestamibi scintigraphy and cell proliferation in primary hyperparathyroidism: a causal or casual relationship? *Surgery* 2003; 134: 41–44.
- Otto D, Boerner AR, Hofmann M, Brunkhorst T, Meyer GJ, Petrick T, et al. Preoperative localization of hyperfunctional parathyroid tissue with (11)C-methionine PET. Eur J Nucl Med Mol Imaging 2004; 31: 1405–1412.
- Apostolopoulos DJ, Houstoulaki E, Giannakenas C, Alexandrides T, Spiliotis J, Nikiforidis G, et al. Techne-

- tium-99m tetrofosmin for parathyroid scintigraphy: comparison to thallium-technetium scanning. *J Nucl Med* 1998; 39: 1433–1441.
- Onoda N, Ishikawa T, Yamada N, Okamura T, Tahara H, Inaba M, et al. Radioisotope-navigated video-assisted thoracoscopic operation for ectopic mediastinal parathyroid. Surgery 2002; 132: 17–19.
- 22. Profanter C, Schmid T, Prommegger R, Bale R, Sauper T, Bodner J. Robot-assisted mediastinal parathyroidectomy. *Surg Endosc* 2004; 18: 868–870.
- Amar L, Guignat L, Tissier F, Richard B, Vignaux O, Fulla Y, et al. Video-assisted thoracoscopic surgery as a first-line treatment for mediastinal parathyroid adenomas: strategic value of imaging. *Eur J Endocrinol* 2004; 150: 141–147.
- 24. Spanu A, Falchi A, Manca A, Marongiu P, Cossu A, Pisu N, et al. The usefulness of neck pinhole SPECT as a complementary tool planar scintigraphy in primary and secondary hyperparathyroidism. *J Nucl Med* 2004; 45: 40–48.
- Leslie WD, Riese KT, Dupont JO, Peterdy AE. Parathyroid adenomas without sestamibi retention. *Clin Nucl Med* 1995; 20: 699–702.
- Bernard F, Lefebvre B, Beuvon F, Langlois MF, Bisson G. Rapid washout of technetium-99m-MIBI from a large parathyroid adenoma. *J Nucl Med* 1995; 36: 241–243.
- Staudenherz A, Kletter K, Leitha TH. Rapid washout of technetium-99m-MIBI from a large parathyroid adenoma. *J Nucl Med* 1995; 36: 1928–1929.
- Smith JR, Oates ME. Radionuclide imaging of the parathyroid glands: patterns, pearls, and pitfalls. *Radiographic* 2004; 24: 1101–1115.
- 29. Pinero A, Rodriguez JM, Ortiz S, Soria T, Bermejo J, Claver MA, et al. Relation of biochemical, cytologic, and morphologic parameters the result of gammagraphy with technetium 99m sestamibi in primary hyperparathyroidism. *Otolaryngol Head Neck Surg* 2000; 122: 851–855.
- 30. Rubello D, Piotto A, Pagetta C, Pelizzo M, Casara D. Ectopic Parathyroid Adenomas Located at the Carotid Bifurcation: The Role of Preoperative Tc-99m MIBI Scintigraphy and the Intraoperative Gamma Probe Procedure in Surgical Treatment Planning. *Clin Nucl Med* 2001; 26: 774–776.
- 31. Axelrod D, Sisson JC, Cho K, Miskulin J, Gauger PG. Appearance of ectopic undescended inferior parathyroid adenomas on technetium Tc 99m sestamibi scintigraphy: a lesson from reoperative parathyroidectomy. *Arch Surg* 2003; 138: 1214–1218.
- Perez-Monte JE, Brown ML, Shad AN, Ranger NT, Watson CG, Carty S, et al. Parathyroid adenomas: accurate and localization with Tc 99m sestamibi SPECT. *Radiology* 1996; 201: 85–91.

Vol. 19, No. 2, 2005 Case Report 159